Original Article

Developmental anomalies induced by permethrin in Gallus domesticus

Shagufta Andleeb*, Shabana Kalsoom, Samra Ghazanfar, Shabana Shaukat and Saira Hanif

Department of Zoology, Division of Science and Technology, University of Education, College Road Township Lahore, Pakistan.

(Article history: Received: September 11, 2014; Revised: November 02, 2014)

Abstract

In present study different doses (0.3125, 0.625, 1.25 and 2.5µg of permethrin/0.1ml/egg) were evaluated for their strength of teratogenicity in developing chicks. The doses were prepared in corn oil and injected into eggs on 4th day of incubation. Following recovery on day 7, the embryos were analyzed morphologically and morphometrically. Morphological studies showed different abnormalities such as spina bifida, gastroschisis, exencephaly, hydrocephaly, micromelia, micrognathia, ectopia cordis, meningocephalocoel and microphthalmia. The morphometric analysis showed significant decrease in body weight and crown- rump length. These results suggest that even lower doses of permethrin are potentially toxic to developing chick.

Key words: Permethrin, teratogenicity, embryotoxicity, Gallus domesticus.

To cite this article: ANDLEEB, S., KALSOOM, S., GHAZANFAR, S., SHAUKAT, S. AND HANIF, S., 2014. Developmental anomalies by permethrin in *Gallus domesticus, Punjab Univ. J. Zool.*, **29**(2): 63-67.

INTRODUCTION

ermethrin is a pyrethroid, with wide use in agriculture, household (Bradberry et al., 2005; Khan et al., 2012) and health (Yoon 2003). Pyrethroids induce bone al., et retardation (Garget al., 2004), morphological as well as skeletal malformations (Bhaskar et al., microcephaly, 2014), micromelia, microphthalmia, exophthalmia, cryptophthalmia, anophthalmia, drooping wrist, kyphosis, short tail, defective nasal pouch, missing of eye ball, pericranial hydrocephaly and cleft palate in addition to histological disorders. like degeneration of jaw muscles. Tissue necrosis of brain, liver and intestine have been reported to be caused by deltamethrin (Khan, 2013). It is also known to cause growth retardation, hematomas, subcutaneous hemorrhage, ectopic viscera, anencephaly, exencephaly, skeletal malformations and significant decrease in wet body weight in chick (Bhaskar et al., 2014). It has been suggested that some pyrethroids also cause developmental neurotoxicity and tumors (Rehman et al., 2014).

Beyond advantages, permethrin is harmful against non-targeted organisms too (El-Magd *et al.*, 2011; Koureas *et al.*, 2012). It can be absorbed through inhalation, oral and dermal routes in human body (Saieva *et al.*, 2004; Nakamura *et al.*, 2007),and causes oxidative stress, changes in the immune system, heart and liver cells in rats (Falcioni *et al.*, 2010; Gabbianelli *et al.*, 2013; Nasuti *et al.*, 2007; Vadhana *et al.*, 2011). Both permethrin and cypermethrin are capable to reduce sperm motility (Yuan *et al.*, 2010), and arrest of spermatogenesis (Issam *et al.*, 2011).

MATERIALS AND MATHODS

Seventy two fresh fertilized eggs of White leg horn (*Gallus domesticus*) were divided into six groups, each with twelve eggs. Among these groups, four were injected with different concentrations of permethrin *i.e.*, 0.3125, 0.625, 1.25 and 2.5 μ g/egg. Group C was intact control, whilst C (vehicle) was experimental control. The eggs were incubated at 37±0.5 °C prior to injection over the layer of cotton under ventilation and moisture. These eggs were rotated twice a day. Thereafter, 0.1 ml of each prepared concentration was injected with the help of sterilized micro applicator by making window in egg shell. These windows were blocked immediately with molten paraffin wax

and eggs were incubated again at 37 ± 0.5 °C. The embryos were recovered on the 8th day of incubation and fixed in Bouin's fluid. Various developmental parameters like wet body weight, crown rump lengths and malformations in chick embryos were noted. The data are expressed as mean ± SEM. Statistical analysis was performed using one-way analysis of variance (ANOVA)-Tukey's multiple comparison test using Prism Graph pad 5 Software (San Diego, CA) to establish significant differences (*P*<0.05) among groups.

RESULTS

Significant (P<0.05) decrease in the body weight among all groups was observed;

when compared with intact controls while CR length of treated groups differ significantly only from intact as well as vehicle control, but not from each other (Table 1). Embryos recovered from intact control and vehicle control group (showing micromelia and microphthalmia in very few cases) were well developed, while those treated with various concentrations of permethrin appeared with meningoencephlocoel, spinabifida, hydrocephaly. micromelia, microophthalmia. ectopiacordis, micrognathia, gastroschisis and exencephaly (Fig 1-2). Dose dependent percentage of these anomalies was observed. these anomalies ectopiacordis. Amona micromelia, microophthalmia and micrognathia were observed in most embryos (Table II).

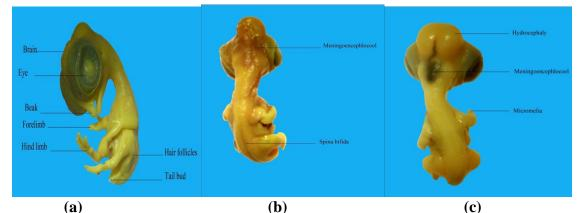

Figure 1 Macrophotographs of chick embryos recovered on day 8 of incubation from (a) Control and dose groups (b)0.3125µg of permethurin/egg showing meningoencephlocoel and spina bifida, and (c) 0.625 µg of permethurin /egg showing hydrocephaly and micromelia.

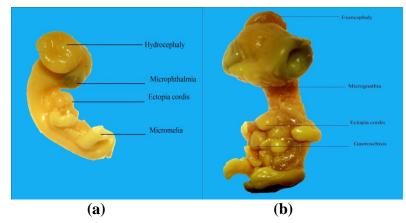

Figure 2 Macrophotographs of chick embryos, recovered on day 8 of incubation from dose groups (a) 1.25μg of permethurin /egg showing hydrocephaly, microphthalmia, ectopiacordis, and micromelia and (b)2.5 μg of permethurin /egg showing ectopiacordis, micrognathia, gastroschisis and exencephaly.

23.26±

0.3825^a

19.55±

0.3114^b

Crown rump

16.27±

0.307^c

injected on 4 th and recovered on 8 th day of incubation											
	С	C(Vehicle)	0.3125µg/egg	0.625µg/egg	1.25µg/egg	2.5µg/egg					
Body weight	940.8±	903.3±	705.6±	578.2±	526.9±	477.6±					
(mg)	6.037 ^a	3.650 ^b	2.607 ^c	2.437 ^d	2.119 ^e	3.646 ^f					

17.64±

0.1882^c

Table I: Effect of different doses permethrin on Body weight and CR length of chick embryos _th .

length (mm) Values are Mean±SEM of 12 replicates. Values not sharing common alphabet indicate significant difference (P<0.05) with each other [One way ANOVA-Tukey's multiple comparison test].

17.28±

0.0883^c

Table II: Morphological abnormalities (%age) produced by permethrin exposure to developing chick embryos on day 8th of incubation.

	С	C(Vehicle)	0.3125µg/egg	0.625µg/egg	1.25µg/egg	2.5µg/egg
Spina bifida	0.00	0.00	8.33	16.67	16.67	8.33
Gastroschisis	0.00	0.00	0.00	8.33	33.33	33.33
Exencephaly	0.00	0.00	0.00	0.00	0.00	16.67
Hydrocephaly	0.00	0.00	16.67	16.67	33.33	25
Micromelia	0.00	16.67	16.67	25	25	83.33
Micrognathia	0.00	0.00	16.67	25	33.33	83.33
Ectopiacordis	0.00	0.00	0.00	25	50	50
Meningocephlocoel	0.00	0.00	16.67	16.67	0.00	33.33
Microphthalmia	0.00	8.33	16.67	16.67	25	50

DISCUSSION

Although permethrin does not accumulate in liver and heart (Santos et al., 2011), but still it is known to be cardio toxic (Vadhana, 2012; Vadhana et al., 2010) and a potential necrotic as well as apoptotic agent (Guvenc et al., 2013). In chick embryo, higher doses of cypermethrin have been reported to reduce the crown rump length, size of eve ball, agnathia(Anwar, 2003b) as micrognathia, reported in present study in case of permethrin, and severe damage to endothelial layer of Bowman's capsule as well as epithelial layer of glomeruli by permethrin(Anwar, 2003a). Permethrin causes reduction in DNA content as well as uric acid (Anwar et al., 2004a). Its prenatal exposure mayaffect brain development and standing ability in mice(Imanishi et al., 2013). It leads to neurobehavioral deficits (Abou-Donia et al., 2001).

Observations demonstrate that in combined form it may promote epigenetic transgenerational inheritance (Manikkam et al., 2012). Permethrin appears to be inducer of histopathological changes in liver including increased sinusoidal spaces in hepatic parenchyma, cytoplasmic vacuolations in

hepatocytes, hepatocytic nuclear condensation, fatty degeneration, hydropic degeneration and necrosis of hepatocytes, tubular necrosis of glomeruli in developing chick and serious testicular damage in mice(Anwar et al., 2004b; Anwar, 2003a; Anwar, 2003c; Jin et al., 2012: Patrick-Iwuanvanwu and Charles, 2014).

16.79±

0.0369^c

From these prospects of previous studies as well as current dose dependent embryotoxic strength, it may be concluded that permethrin is attributed to teratogenicity. These findings suggest he use of insecticide with immense care, following recommended doses.

REFERENCES

ABOU-DONIA. M.B., GOLDSTEIN, L.B.. JONES, K.H., ABDEL-RAHMAN, A.A., DAMODARAN, T.V., DECHKOVSKAIA, A.M., BULLMAN, S.L., AMIR, B.E. AND KHAN, W.A., 2001. Locomotor and sensorimotor performance deficit in rats following exposure to pyridostigmine bromide, DEET, and permethrin, alone and in combination. Toxicol. Sci.: an official J.Soc. Toxicol., 60(2): 305.

Copyright 2014, Dept. Zool., P.U., Lahore, Pakistan

- ANWAR, K.K., ALI, S.S. AND SHAKOORI, A.R., 2004a. Effect of a single sublethal dose of permethrin on the biochemical components of developing muscle in chick embryo. *Pak.J.Zool.*, **36**(1): 7-12.
- ANWAR, K.K., ALI, S.S. AND SHAKOORI, A.R., 2004b. Effect of a single sublethal dose of permethrin on the development of liver in chick embryo. *Pak.J.Zool.*, **36**(1): 59-68.
- ANWAR, K., 2003a. Effect of permethrin treatment on the kidney of newly hatched chick (Gallus domesticus). *Pak.J. Appl.Sci.*, **3**(5): 317-330.
- ANWAR, K., 2003b. Toxic Effects of Cypermethrin on the Biochemistry and Morphology of 11th Day Chick Embryo (Gallus domesticus). *J.Appl.Sci.*, **3**: 432-445.
- ANWAR, K., 2003c. Toxicological effect of single treatment of permethrin injected into the eggs on'0'day of incubation on the liver of newly hatched chick. *Online J. Biol. Sci*, **3**: 660-673.
- BHASKAR, N., SHAHANI, L., AND BHATNAGAR, P., 2014. Morphological and Skeletal Abnormalities Induced by Commercially Available Insecticides Colonel-s-« and Decis-« in the Developing Embryo of Gallus domesticus. *Int. J. Pharm. Sci. Rev. Res.*, **26** (1):140-148.
- BRADBERRY, S.M., CAGE, S.A., PROUDFOOT, A.T. AND VALE, J.A., 2005. Poisoning due to pyrethroids. *Toxicol. Rev.*, **24**(2): 93-106.
- EL-MAGD, S.A.A., SABIK, L.M. AND SHOUKRY, A., 2011. Pyrethroid toxic effects on some hormonal profile and biochemical markers among workers in pyrethroid insecticides company. *Life Sci. J.*, **8**(1): 311-322.
- FALCIONI, M.L., NASUTI, C., BERGAMINI, C., FATO, R., LENAZ, G. AND GABBIANELLI, R., 2010. The primary role of glutathione against nuclear DNA damage of striatum induced by permethrin in rats. *Neuroscience*, **168**(1): 2-10.
- GABBIANELLI, R., PALAN, M., FLIS, D.J., FEDELI, D., NASUTI, C., SKARYDOVA, L. AND ZIOLKOWSKI, W., 2013. Imbalance in redox system of rat liver following permethrin treatment in adolescence and neonatal age. *Xenobiotica*, **43**(12): 1103-1110.

- GARG, U.K., PAL, A.K., JHA, G.J., AND JADHAO, S.B., 2004. Pathophysiological effects of chronic toxicity with synthetic pyrethroid, organophosphate and chlorinated pesticides on bone health of broiler chicks. *Toxicol. Pathol.*, **32** (3):364-369.
- GUVENC, D., KABAK, Y.B., ATMACA, E., AKSOY, A. AND GUVENC, T., 2013. Examination of caspase-dependent apoptotic and necrotic changes in rat kidney exposed to different doses of permethrin. *Biotechnic.Histochem.*, **88**(2): 76-85.
- S., OKURA, IMANISHI, M., ZAHA, Η.. YAMAMOTO, T., AKANUMA, Η., NAGANO. R., SHIRAISHI, Η.. FUJIMAKI, H. AND SONE, H., 2013. Prenatal exposure to permethrin influences vascular development of fetal brain and adult behavior in mice offspring. Environ. Toxicol., 28(11): 617-629.
- ISSAM, C., ZOHRA, H., MONIA, Z. AND HASSEN, B.C., 2011. Effects of dermal sub-chronic exposure of pubescent male rats to permethrin (PRMT) on the histological structures of genital tract, testosterone and lipoperoxidation. *Experiment.Toxicol. Pathol.*, **63**(4): 393-400.
- JIN, Y., LIU, J., WANG, L., CHEN, R., ZHOU, C., YANG, Y., LIU, W. AND FU, Z., 2012. Permethrin exposure during puberty has the potential to enantioselectively induce reproductive toxicity in mice. *Environ.Int.*, **42**: 144-151.
- KHAN, A., AHMAD, L. AND KHAN, M.Z., 2012. Hemato-biochemical changes induced by pyrethroid insecticides in avian, fish and mammalian species. *Int. J. Agric. Biol.*, **14**: 834-842.
- KHAN, M.K.A., 2013. Teratogenic effect of sublethal doses of deltamethrin in mice. *Pak. J.Zool.*, **45**(3): 857-864.
- KOUREAS, M., TSAKALOF, A., TSATSAKIS, A., AND HADJICHRISTODOULOU, C. 2012. Systematic review of biomonitoring studies to determine the association between exposure to organophosphorus and pyrethroid insecticides and human health outcomes. *Toxicol.Lett.*, **210** (2):155-168.
- MANIKKAM, M., TRACEY, R., GUERRERO-BOSAGNA, C. AND SKINNER, M.K.,

2012. Pesticide and insect repellent mixture (permethrin and DEET) induces epigenetic transgenerational inheritance of disease and sperm epimutations. *Repro.Toxicol.*, **34**(4): 708-719.

- NAKAMURA, Y., SUGIHARA, K., SONE, T., ISOBE, M., OHTA, S., AND KITAMURA, S. 2007. The in vitro metabolism of a pyrethroid insecticide, permethrin, and its hydrolysis products in rats. *Toxicol.*,**235** (3):176-184.
- NASUTI, C., GABBIANELLI, R., FALCIONI, M.L., DI STEFANO, A., SOZIO, P. AND CANTALAMESSA, F., 2007. Dopaminergic system modulation, behavioral changes, and oxidative stress after neonatal administration of pyrethroids. *Toxicol.*, **229**(3): 194-205.
- PATRICK-IWUANYANWU, K.C. AND CHARLES, I.A., 2014. Biochemical and histological changes in liver and kidney in male Wistar albino rats following exposure to Solignum-«: a permethrincontaining wood preservative. J. Xenobio., 4(1): 40-45.
- REHMAN, H., AL THBIANI AZIZ, S.Ś., ABBAS, Z.K., MOHAN, A. AND ANSARI, A.A., 2014. Systematic review on pyrethroid toxicity with special reference to deltamethrin. J. Entomol.Zool.Stud., 2(5): 60-70.
- SAIEVA, C., APREA, C., TUMINO, R., MASALA, G., SALVINI, S., FRASCA, G., GIURDANELLA, M.C., ZANNA, I., DECARLI, A., AND SCIARRA, G., 2004. Twenty-four-hour urinary excretion of ten pesticide metabolites in healthy adults in two different areas of Italy

(Florence and Ragusa). *Sci. Tot. Environ.*,**332** (1):71-80.

- SANTOS, M.N.A., RODRIGUES, M.V., ÜREAS, M.A. AND REYES, F.G., 2011. Deltamethrin and Permethrin in the liver and heart of Wistar rats submitted to oral subchronic exposure. *J. Brazilian Chem. Soc.*, **22**(5): 891-896.
- VADHANA, D., 2012. Effect of Permethrin on Rat Heart.
- VADHANA, M.S., CARLONI, M., NASUTI, C., FEDELI, D. AND GABBIANELLI, R., 2011. Early life permethrin insecticide treatment leads to heart damage in adult rats. *Experiment.Gerontol.*, **46**(9): 731-738.
- VADHANA, M.D., NASUTI, C. AND GABBIANELLI, R., 2010. Purine bases oxidation and repair following permethrin insecticide treatment in rat heart cells. *Cardiovas.Toxicol.*, **10**(3): 199-207.
- YOON, K.S., GAO, J.R., LEE, S.H., CLARK, J.M., BROWN, L. AND TAPLIN, D., 2003. Permethrin-resistant human head lice, Pediculus capitis, and their treatment. *Arch.Dermatol.*, **139**(8): 994-1000.
- YUAN, C., WANG, C., GAO, S.Q., KONG, T.T., CHEN, L., LI, X.F., SONG, L. AND WANG, Y.B., 2010. Effects of permethrin, cypermethrin and 3phenoxybenzoic acid on rat sperm motility in vitro evaluated with computerassisted sperm analysis. *Toxicol.in Vitro*, **24**(2): 382-386.